

● 64 YEARS OLD ♂

- History : Longstanding pain of RT Shoulder, not responding to conservative treatment, mainly with movements
Severe Night pain

N.P.

1

- On Examination: Almost FROM, but with pain
- ↓ Muscle strength in empty can position
- Localized tenderness over subacromial space

N.P.

2



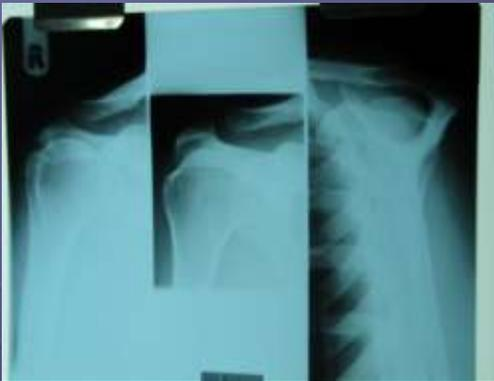

N.P.

3



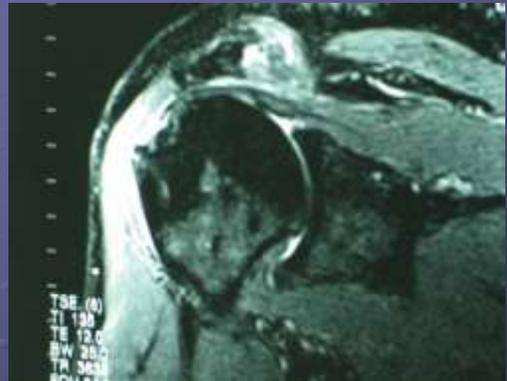

N.P.

4



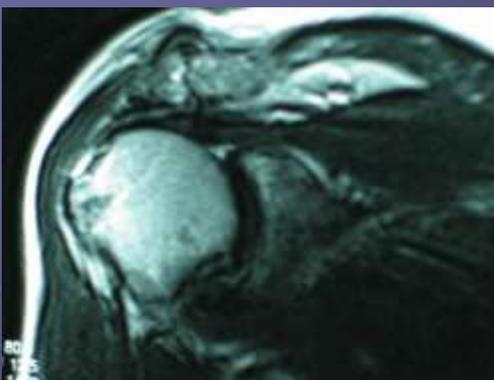

N.P.

5